

International Team for Implantology Study Club in a Box

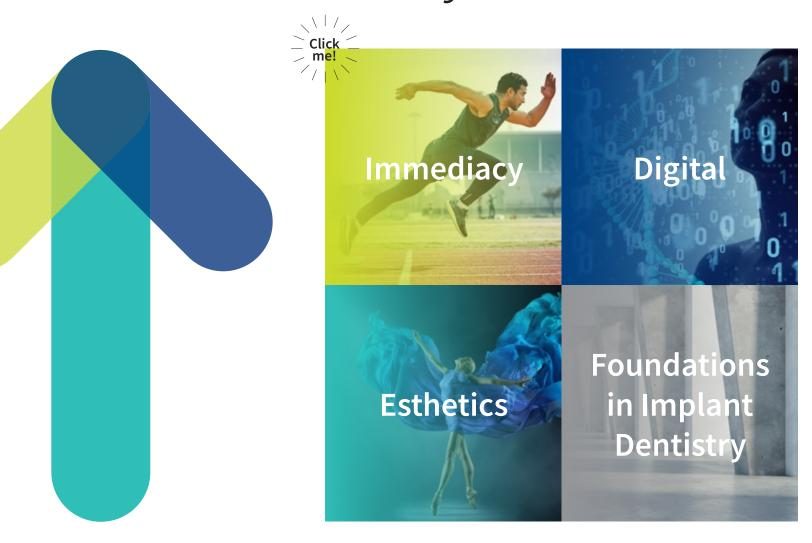

ITI Study Club in a Box

Immediacy

International Team for Implantology

Immediate Implant Placement

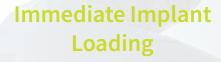

Consensus Conference

Forum Implantologicum

ITI Treatment Guide Vol. 14 **Immediate Implant Placement and Loading**



Clinical Case (6x)





ITI Asks Why (2x)



Consensus Conference

Immediate Implant Placement and Loading





Consensus Conference (2x)



Congress Lecture





Clinical Case VIDEO (2x)



Clinical Case



Webinar



Clinical Case (3x)

Learning Module



Back to home

Immediate Implant Placement

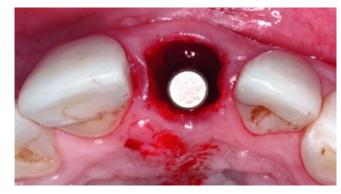

Picture 1. Courtesy of Dr. Eduardo Lorenzana

1.		Consensus Conference	<u>Implants in Post-Extraction Sites</u>	Stephen T Chen	6 min read
2.		Consensus Conference	Esthetic Outcomes following Immediate and Early Implant Placement in the Anterior Maxilla	Stephen T Chen	3 min read
3.		Congress Lecture	Post-Extraction Ridge Alteration – A Risk for Esthetics	Stephen T Chen	28 min
4.	<u></u>	Webinar	Post-Extraction Implant Placement: When Immediate, When Early and When Late?	Stephen T Chen	58 min
5.	\bigcirc	Clinical Case VIDEO	Immediate Implant Placement – Immediate Temporary Guided Surgery in the Aesthetic Zone	<u>Nikos Mattheos</u>	14 min
6.	\bigcirc	Clinical Case VIDEO	Immediate Implant Placement with Simultaneous Bone and Soft Tissue Augmentation Using Bone and Soft Tissue Substitutes	Algirdas Puisys	15 min
7.		Clinical Case	Replacing Four Upper Incisors with a Screw-Retained Bridge on Two Implants	Krzysztof Chmielewski	9 min



Immediate Implant Loading

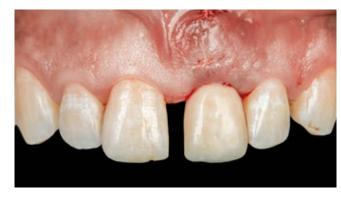

Picture 2. Courtesy of Dr. Adam Hamilton

1.	Consensus Conference	Immediate Loading vs. Early/Conventional Loading of Immediately Placed Implants in Partially Edentulous Patients from the Patients' Perspective	Guy Huynh-Ba Thomas Oates	2 min read
2.	Forum Implantologicum	Early Implant Placement Following Single Tooth Extraction in the Esthetic Zone with Contour Augmentation – Selection Criteria, Surgical Procedures and Long-Term Results	Daniel Buser Vivianne Chappuis Simone F. M. Janner Urs Belser	26 min read
3.	Learning Module	Immediate Restoration and Loading	Diego Bechelli	36 min
4.	Webinar	Implant Placement and Loading Protocols in Partially Edentulous Patients: Findings from the 6th ITI Consensus Conference	Adam Hamilton	1h 14 min
5.	Clinical Case	Immediate Loading of an Anterior Implant with a Prefabricated Crown	Adam Hamilton	9 min
6. P	Clinical Case	Replacing Four Upper Incisors with a Screw-Retained Bridge on Two Implants	Krzysztof Chmielewski	9 min
7.	Clinical Case	Replacing Three Mandibular Posterior Teeth with an Immediately Loaded Fixed Dental Prosthesis	Wiebe Derksen	9 min

Back to home

ITI Treatment Guide Vol. 14

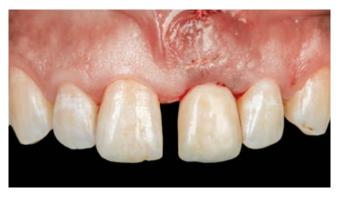

Picture 2. Courtesy of Dr. Adam Hamilton

1.	Clinical Case	Immediate Implant Placement and Immediate Provisionalization with a Prefabricated-Shell Provisional Crown	<u>Arndt Happe</u>	15 min
2.	Clinical Case	Immediate Implant Placement to Replace a Fractured Central Incisor in a Young Patient and Management of Long Term Implant Infraposition	Amélie Mainjot France Lambert	15 min
3.	Clinical Case	Immediate Implant Placement with Static Computer-Aided Implant Surgery and Immediate Loading in the Esthetic Zone with Prefabricated CAD/CAM Provisional Implant Restorations	Alejandro Lanis Luiz Henrique Gonzaga Adam Hamilton	15 min
4.	Clinical Case	Replacement of a Maxillary Left Canine with a Cemented Crown on an Immediately Placed Bone-Level Tapered Implant Using a One-Abutment, One-Time Approach	Krzysztof Chmielewski Björn Roland	15 min
5.	Clinical Case	Guided Immediate Placement of a Ceramic Implant in a Maxillary Right Second Premolar and Immediate Restoration with a CAD/CAM- Fabricated Provisional Crow	Andre Chen	15 min
6. S	Clinical Case	Replacement of an Endodontically Compromised Mandibular Left First Molar with Immediate Implant Placement and a Sealing Socket Abutment (SSA)	Gary Finelle	15 min

Back to home

ITI Treatment Guide Vol. 14

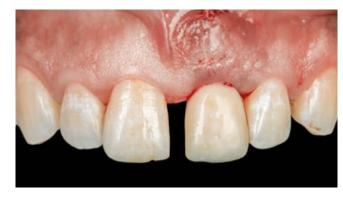

Picture 2. Courtesy of Dr. Adam Hamilton

7.	Webinar	Decision-making for Immediate Implants	France Lambert	1h7min
8.	ITI Asks Why	Replacement of a Maxillary Left Canine with a Cemented Crown on an Immediately Placed Bone-Level Tampered Implant Using a One-Abutment, One-Time Approach	Krzysztof Chmielewski Anthony John Dickinson	37 min
9.	ITI Asks Why	Immediate Implant Placement with Static Computer-Aided Implant Surgery and Immediate Loading in the Aesthetic Zone with Prefabricated CAD/CAM Provisional Implant Restorations	Alejandro Lanis Anthony John Dickinson	43 min
10.	Consensus Conference	Clinical Performance of Immediately Placed and Immediately Loaded Single Implants in the Esthetic Zone		11 min
11.	Consensus Conference	Selection Criteria for Immediate Implant Placement and Immediate Loading for Single Tooth Replacement in the Maxillary Esthetic Zone		14 min

ITI Study Club in a Box

Digital



1

Digital Impression and Digital Treatment Planning



Consensus Conference



Forum Implantologicum



Congress Lecture



Clinical Case



Clinical Case VIDEO (2x)





Forum Implantologicum (3x)



Webinar (2x)

Digital Dentistry BOX 1



Digital Impression and Digital Treatment Planning

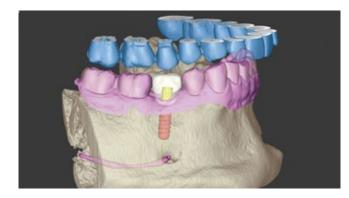

Picture 3. Courtesy of Dr. Tim Joo

1.		Consensus Conference	Accuracy of Different Dental Impression Techniques for Implant-Supported Dental Prostheses	<u>Tabea Flügge</u> <u>Daniel Wismeijer</u> <u>Ping Wang</u>	2 min read
2.		Forum Implantologicum	Pre-Operative Analysis and Treatment Planning in Digital Implant Dentistry	Florian Kernen Tabea Flügge	16 min read
3.		Congress Lecture	Digital Approach to Implant Dentistry	German Gallucci	59 min
4.	#\\\\\\\\\\\\\\\\\\\\\\\\\\\\\\\\\\\\\	Clinical Case	Replacing a Mandibular Second Premolar with a Chairside-Fabricated Crown	Tim Joda	9 min
5.		Clinical Case VIDEO	Edentulous Patients – Digital Approach	Algirdas Puisys	33 min
6.		Clinical Case VIDEO	AI & Digital Dentistry	Romain Doliveux	20 min

Digital Dentistry BOX 2

Back to home

Digital Implant Prosthodontics



Picture 4. Courtesy of Dr. Tim Joda

1.		Forum Implantologicum	Variables Affecting the Accuracy of Static Computer-Assisted Implant Surgery: Bridging the Gap Between Clinical Success and Broad Application	Karim El Kholy Simone F. M. Janner Ramona Buser Daniel Buser	16 min read
2.		Forum Implantologicum	Computer-Assisted Implant Surgery (CAIS) and Available Surgical Tools in Daily Practice: Clinical Experience	Ali Tahmaseb Jobine te Poel Daniel Wismeijer	13 min read
3.		Forum Implantologicum	Current State of CAD/CAM Technology in Implant Dentistry	Dean Morton Waldemar D. Polido Wei-Shao Lin	10 min read
4.	⊗ 1	Webinar	<u>Digitally assisted implant prosthodontics –</u> <u>all the tips and tricks you need to know</u>	German Gallucci	59 min
5.	<u></u>	Webinar	Restorative Dentistry in Times of Digitalization	<u>Irena Sailer</u>	57 min

ITI Study Club in a Box

Esthetics





1

Implant Placement & Restoration in the Esthetic Zone



Consensus Conference (3x)



Forum Implantologicum (2x)



Congress Lecture



Webinar



Clinical Case (2x)

Soft Tissue Management in the Esthetic Zone



Consensus Conference (2x)



Clinical Case (2x)



Esthetics BOX 1



Implant Placement & Restoration In The Esthetic Zone

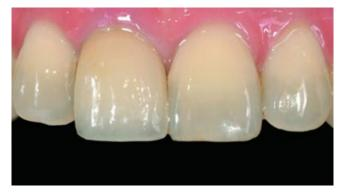

Picture 5. Courtesy of Dr. Chatchai Kunavisarut

1.		Consensus Conference	Influence of Restorative Procedures on Esthetic Outcomes	William Martin Adrien Pollini Dean Morton	2 min read
2.		Consensus Conference	Esthetics in Implant Dentistry		3 min read
3.		Consensus Conference	Esthetic Outcomes following Immediate and Early Implant Placement in the Anterior Maxilla	Stephen T Chen	2 min read
4.		Forum Implantologicum	The Benefits and Limitations of Zirconia as a Restorative Material for Fixed Restorations Supported by Dental Implants: A Current Status	<u>Laurent Marchand</u>	15 min read
5.		Forum Implantologicum	Clinical Variables for Successful Esthetic Outcomes of Implant Prosthodontics	Ignacio Pedrinaci Elli Kotina Neil Griseto Adam Hamilton German O. Gallucci	9 min
6.		Congress Lecture	Interdisciplinary Esthetic Approach	Diego Bechelli	15 min
7.	(S),	Webinar	Esthetic Risk Assessment in Implant Dentistry in Partially Edentulous and Edentulous Patients	<u>William Christopher</u> <u>Martin</u>	1 h
8.	(M)	Clinical Case	Replacement of an Upper Right Central Incisor with a Root Fracture, Early Placement of an RC Bone Level Implant, Variobase Abutment	Chatchai Kunavisarut	9 min
9.		Clinical Case	Replacement of an Ankylosed Central Incisor with a Gingival Recession: Tooth Extraction with Socket Grafting and Late Implant Placement with Simultaneous Contour Augmentation	<u>Daniel Buser</u>	9 min

Esthetics BOX 2



Soft Tissue Management In The Esthetic Zone

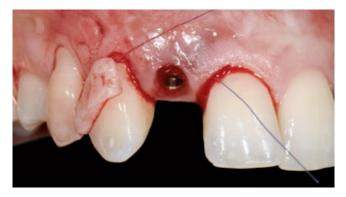

Picture 6. Courtesy of Dr. Paolo Casentin

1.	Consensus Conference	Soft Tissue Augmentation Procedures for Mucosal Defects in the Esthetic Zone	Robert Alan Levine Guy Huynh-Ba David L Cochran	2 min read
2.	Consensus Conference	Esthetic Outcomes following Immediate and Early Implant Placement in the Anterior Maxilla	Stephen T Chen Daniel Buser	3 min read
3.	Clinical Case	Periodontal Plastic Surgery and Prosthetic Procedures to Treat Peri-Implant Soft-Tissue Dehiscences	<u>Paolo Casentini</u>	15 min read
4.	Clinical Case	Early Implant Placement, Contour Augmentation, and Autologous Connective-Tissue Graft Using a Tunneling Technique to Replace an Upper Incisor with Generalized Gingival Recession	Eduardo R Lorenzana Jason Gillespie	15 min read

ITI Study Club in a Box



Click me!



Foundations in Implant Dentistry

1

Surgical Concepts



Learning Module (3x)



Congress Lecture



Clinical Case (2x)

Foundations in Implant Dentistry BOX 1 Back to home



Surgical Concepts

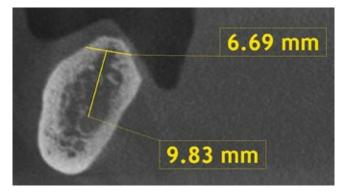

Picture 7. Courtesy of Dr. Paolo Casentini

1.	Learning Module	Flap Design	Merete Aaboe	21 min
2.	Learning Module	Flap Closure	Aileen Bell	32 min
3.	Learning Module	The SAC Classification	Anthony S Dawson	21 min
4.	Congress Lecture	Minimally Invasive Approach to Minimize Surgical Complications	France Lambert	30 min
5.	Clinical Case	Replacement of a Maxillary Left First Molar Using an Early Loading Protocol	<u>Daniel Buser</u>	9 min
6.	Clinical Case	Rehabilitation of a Mandibular Distal Extension Situation in a 89-year-old Patient with an Implant-supported Fixed Dental Prosthesis	<u>Daniel Buser</u>	9 min